

Orthopedic Foundation for Animals

2300 E Nifong Blvd, Columbia, MO 65201-3806 Phone: (573) 442-0418; Fax: (573)875-5073 *www.ofa.org*, A not-for-profit organization

Call Name:	JACOB
Registered Name:	BELOZOR JACK BE NIMBLE
Sex/Breed:	M SILKEN WINDHOUND
Microchip/Tattoo:	956000010171886
Registration No:	P851699
Date of Birth:	11/20/2017
Owner Name:	MICHELE FINK
Co-owner Name:	SUZANNE LIGGETT
Owner Address:	10769 HULBERT RD
City/State/Postal:	BRINSTON ON KOE 1C0
Email:	fink.michele@yahoo.ca
Telephone:	613-315-3813

I hereby certify that the animal examined is the animal described on this application, and understand that the results of this exam will be submitted by the examining ophthalmologist to the database for statistical gathering purposes. I understand that only passing results will be released to the public unless the initials of a registered owner or authorized agent appear in the authorization box below which permits the OFA to release non-passing results to the public. I further understand that ALL results, both passing and non-passing, will be made available to ophthalmologists who may examine this dog at a future date.

Signature of owner or authorized agent/representative

12/09/2022

Date of Exam (mm/dd/yyyy)

Х	I DID verify the microchip/tattoo on this dog.
	I DID NOT verify the microchip/tattoo on this dog.
	NO MICROCHIP/TATTOO PRESENT
	ify that I have performed this ophthalmic examination using nacological mydriasis, ophthalmoscopy, and biomicroscopy.
FR	ANCK OLLIVIER DVM DACVO 352 12/09/2022
Signa	ture/ACVO#/Date
Exan	n registration number:
	224D88

Companion Animal Eye Registry (CAER)

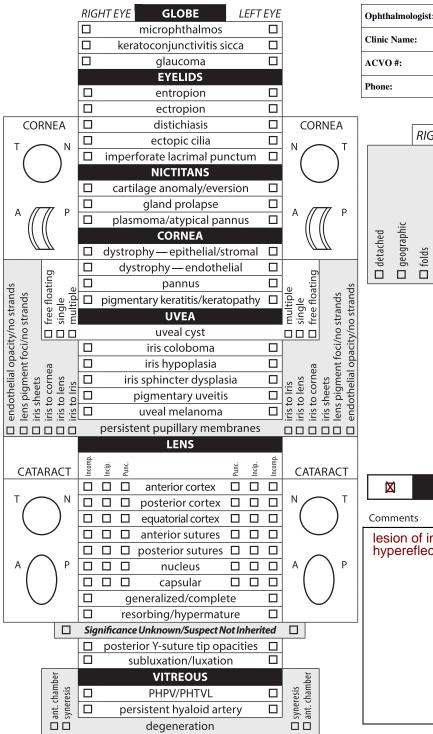

Ophthalmologist: FRANCK OLLIVIER DVM DACVO 352 514-375-4713 **RIGHT EYE FUNDUS** LEFT EYE retinal detachment retinal atrophy— generalized CMR/CMR-like retinopathy geographic detached other presumed □ folds inherited retinopathy retinal dysplasia choroidal hypoplasia coloboma optic nerve coloboma optic nerve hypoplasia micropapilla **OTHER CONDITIONS** Unlisted conditions suspected as inherited. Describe in comments Unlisted conditions suspected as not inherited NORMAL X lesion of inactive chorioretinitis left eye (2 hypereflective spots dorso lateral to the ONH)

> 03/16/21 © American College of Veterinary Ophthalmologists